Management of Women with Low-grade Squamous Intraepithelial Lesions (LSIL)*

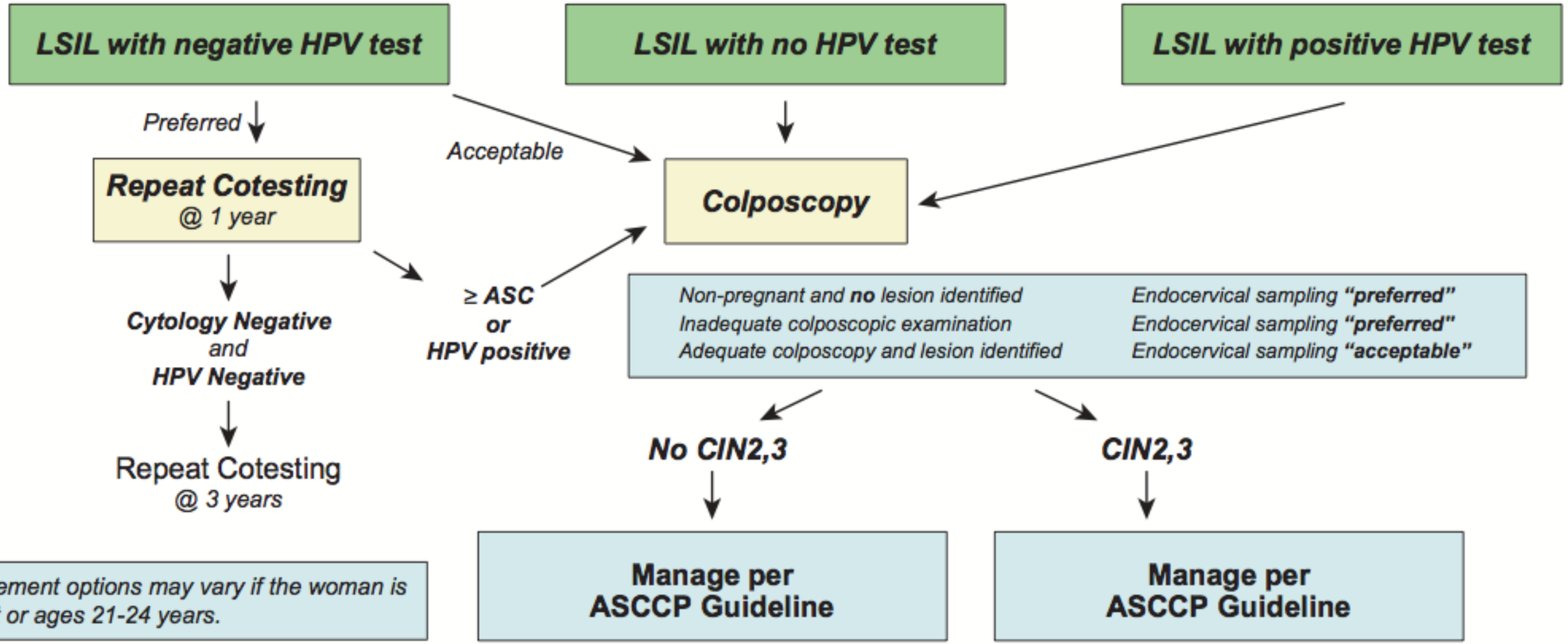

* Management options may vary if the woman is pregnant or ages 21-24 years.

© Copyright, 2013, American Society for Colposcopy and Cervical Pathology. All rights reserved.